DRUG INDUCED ACUTE KIDNEY INJURY: AN EXPERIMENTAL ANIMAL STUDY

Muhammad Waqar Aslam Khan, Rizwan Aziz Qazi*, Muhammad Ashraf**, Naila Bashir*, Maryam Waqar***, Bushra Tayyaba Khan

Army Medical College/National University of Medical Sciences (NUMS) Rawalpindi Pakistan, *Pakistan Institute of Medical Sciences Islamabad Pakistan, **NESCOM Hospital Islamabad Pakistan, ***Armed Forces Institute of Dentistry (AFID)/National University of Medical Sciences (NUMS) Rawalpindi Pakistan

ABSTRACT

Objective: To assess the extent of drug induced nephrotoxicity in laboratory animals for determining the role and extent of iatrogenic kidney damage in patients exposed to nephrotoxic drugs in various clinical setups. *Study Design:* Randomized control trail.

Place and Duration of study: Pharmacology department and animal house of Army Medical College from Jan 2011 to Aug 2011.

Material and Methods: Thirty six mixed breed rabbits were used in this study. Animals were randomly divided into six groups consisting of six rabbits in each. Groups were named A, B, C, D, E and F. Group A was control group. Group B was given 0.9% normal saline. Group C rabbits were given acute nephrotoxic single dose of amphotericin B deoxycholate. Group D received 0.9% normal saline 10ml/kg followed by amphotericin B infusion. Group E was injected acute nephrotoxic regimen of cyclosporine and amphotericin B infusion. Group F received saline loading along with acute nephrotoxic regimen of cyclosporine and amphotericin B infusion.

Results: Biochemical and histopathological analysis showed significant kidney injury in rabbits exposed to acute nephrotoxic doses of amphotericin B and cyclosporine. Toxicity was additive when the two drugs were administered simultaneously. Group of rabbits with saline loading had significantly lesser kidney damage.

Conclusion: Iatrogenic acute kidney damage is a major cause of morbidity in experimental animals exposed to such nephrotoxic drugs like amphotericin B and cyclosporine, used either alone or in combination. Clinical studies are recommended to assess the extent of iatrogenic renal damage in patients and its economic burden. Efficient and cost effective protective measure may be adopted in clinical setups against such adverse effects.

Keywords: Iatrogenic, Interstitial cells, Morbidity.

This is an Open Access article distributed under the terms of the Creative Commons Attribution License (http://creativecommons.org/licenses/by/4.0), which permits unrestricted use, distribution, and reproduction in any medium, provided the original work is properly cited.

INTRODUCTION

Acute kidney injury (AKI) is a syndrome characterized by a rapid (hours to days) deterioration of kidney function¹. Nephrotoxicity is frequently seen with many medications in common use today. This is not surprising given the bed's significant exposure renal to administered medication as it receives 25% of the resting cardiac output over a large endothelial surface area. With a high metabolic rate involving numerous enzymes and transtubular cell transport processes, renal glomerular, tubular and interstitial cells may come in contact with

and their metabolites drugs at greater concentrations than expected. Some medications can affect the vasoregulatory mechanisms of the kidney to cause a functional limitation. Nephropathy is often recognized only when filtration is affected as seen by a rise in blood urea and serum creatinine, because there are as yet no good serologic markers to determine the subtle insults to the kidneys. In a 1 year survey involving 55 centers, the Societe de Nephrologie identified 18.3% of acute renal failure (ARF) cases as drug-related. These cases were diagnosed as either acute tubular necrosis (ATN) or acute interstitial nephritis (AIN)². A study conducted in a tertiary care unit in Spain revealed that half of the ARF episodes developed during and hospitalization in medical surgical departments were drug-related³. The short-term

Correspondence: Dr Muhammad Waqar Aslam Khan, Dept of Pharmacology, Army Medical College Rawalpindi Pakistan *Email: drwaqarkhan@yahoo.com*

Received: 10 Apr 2017; revised received: 04 Jul 2017; accepted: 14 Jul 2017

effects of AKI are acute deterioration in renal function and uraemia⁴.

MATERIAL AND METHODS

Thirty six mixed breed rabbits (both male and female) were purchased from the local market. Rabbits were 7-12 months of age and weighed between 1 and 1.7 kg at the beginning of the study. They were kept at standard laboratory conditions in animal house of Army Medical College Rawalpindi from Jan 2011 to Aug 2011 and acclimatized for one week. They were provided tap water ad libitum for drinking purpose and all rabbits consumed same standard diet consisting of grass, carrots, turnips, peas and grain. Twelve hour light and dark cycle was Bristol Myers Squibb, Turkey), 4mg/kg as slow IV infusion diluted in 5% dextrose water and sacrificed on 6th day. Group D received 0.9% normal saline 10ml/kg followed by amphotericin B infusion, 4mg/kg⁷. Group E was injected acute nephrotoxic regimen of cyclosporine⁸ (inj sandimmune, Novartis, Pakistan), in a dose 25mg/kg/d divided in two equal doses for five days. On 5th day amphotericin B infusion was also given. Group F received saline loading along with acute nephrotoxic regimen of cyclosporine, amphotericin B infusion given on 5th day.

Blood samples were collected twice from each animal during the study. First sample determined baseline values whereas 2nd sample was taken just before sacrificing the animal.

Table: Effects of coadministration of amphotericin B and cyclosporine on renal functions of rabbit; Group A (Control) vs Group E (Amphotericin B + cyclosporine): Serum analysis:

	Day-1		Day-6	
Test	G-A	G-E	G-A	G-E
Serum urea	4.96	6.31	6.11	17.1
(mmol/l)	± 0.25	± 0.2	± 0.64	± 1.89
		<i>p</i> <0.0		
S.Creatinine	98.83	70.16	91.16	141.5
(µmol/l)	± 1.81	± 1.01	± 4.01	± 7.78
		<i>p</i> <0.01		
S.Sodium	138.83	142.5	139.16	133.66
(mmol/l)	± 0.3	± 1.56	± 0.47	± 2.12
· · ·		<i>p</i> <0.01		
S.Potassium	4.91	4.28	4.93	6.58
(mmol/l)	± 0.04	± 0.16	± 0.04	± 0.44
		<i>p</i> <0.01		

Results represent as mean \pm SEM (standard error of mean) n=6.

maintained⁵.

Animals were randomly divided into six groups consisting of six rabbits in each. Groups were named A, B, C, D, E and F. Group A was control group that was kept without intervention and sacrificed on 6th day. Group B was given 0.9% normal saline, 10ml/kg/ day for five days and sacrificed on 6th day. In Group C no intervention was done for first 4 days, on 5th day rabbits were given acute nephrotoxic single dose of amphotericin B deoxycholate⁶ (inj Fungizone, Blood urea, serum creatinine and serum electrolytes (sodium and potassium) estimation was done. Measurement of blood urea and serum creatinine still remain among the most important means for assessing the degree of renal damage^{9,10}. All animals were sacrificed at the end of experiment, both kidneys removed and preserved in 10% formaline for histopathology. Microscopic examination was carried out on sections of rabbit kidney. Specimens were examined for tubular necrosis which was graded as follows¹¹:, 0=No cell necrosis, 1=Mild, only single cell necrosis in sparse tubules, 2=Moderate, more than one cell involved in sparse tubules, 3=Marked, tubules exhibiting total necrosis in almost every power field, 4=Massive total necrosis.

RESULTS

No biological or histological evidence of renal injury observed from examination of blood and kidney tissue of animals from group A that tubules that showed marked nephrotoxicity. Group D served as saline loading group, showed significant nephroprotective role of saline loading. In group E, coadministration of amphotericin B and cyclosporine resulted in marked nephrotoxicity as evident from acute rise in blood urea, serum creatinine, hyponatremia and hyperkalemia, and marked, grade-3 necrosis of renal tubules (fig-1 & 2). Group F was marked as group of sodium loading with coadministration of amphotericin B

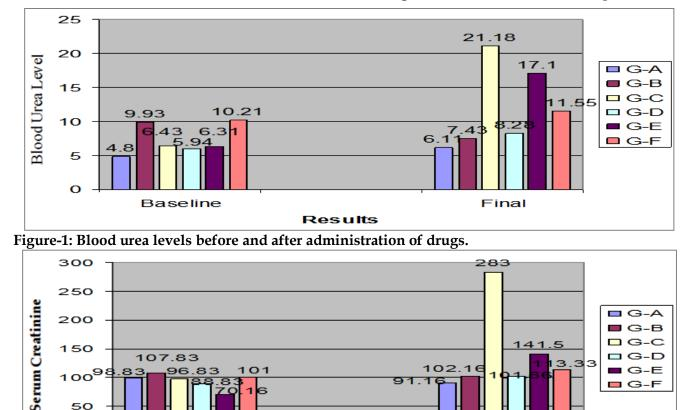

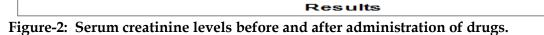

101

served as control group. Similarly normal biological values and intact renal architecture noted in group B. Post dose blood samples of Group C revealed acute rise in blood urea and serum creatinine levels in excess of 200%. Serum electrolytes remained unchanged because of short post dose period of 24 hours¹⁰. Histopathology showed marked, grade-3 necrosis of renal

.83

Baseline

100⁹⁸

50

ο

and cyclosporine and showed significant nephroprotective role of saline loading in this group (table).

Final

🗖 G-E

G-F

DISCUSSION

Amphotericin B is a polyene macrolide broad spectrum antibiotic with excellent antifungal properties¹². Despite the development of a number of new antifungal agents, amphotericin B formulated as a suspension remains one of the most effective broad-spectrum¹³ antifungal agents available for clinical use in the treatment of systemic fungal infections¹⁴ however some strains of candida albicans show resistance to it15. The drug must be administered intravenously and is associated with numerous side effects¹⁶. One of the major deterrents in its prescription is its nephrotoxicity17. Amphotericin B contains hydrophilic as well as lipophilic regions¹⁸. It binds to the sterol component of cell membrane and leads to alterations in cell permeability causing cell death. While amphotericin B has a higher affinity for the ergosterol component of the fungal cell membrane, it can also bind to the cholesterol component of the mammalian cell leading to cytotoxicity19. About 80% of patients administered with therapeutic doses of amphotericin B for three or more days develop laboratory evidence of renal injury¹⁶. In a study conducted in 2001, it was discovered that patients who received parenteral amphotericin B therapy and developed acute renal failure had substantially higher mortality, longer hospital stay, and higher cost of treatment than those who did not have acute renal failure²⁰. Measurement of blood urea and serum creatinine still remains among the most important means for assessing the degree of renal damage¹⁴.

Cyclosporine is a cyclic polypeptide with 11 amino acids of fungal origin. It was obtained from a fungus and introduced in 1977 as a highly selective immunosuppressant drug which has markedly increased the success of organ transplantations²¹ and is widely used in transplant centres²². Cyclosporine has significant nephrotoxicity, it can cause abnormalities of glomerular filtration rate, proximal and distal tubular function resulting in hyperkalemia, hyponatremia and acidosis^{23,24}. Cyclosporine has to be given over an extended period. This prolonged therapy can result in cyclosporineinduced nephrotoxicity. Acute and chronic nephrotoxicity of this drug is a major drawback of current immunosuppressive regimens²⁵.

Usually it has to be given concurrently with amphotericin B. The combined administration of amphotericin B and cyclosporine is frequent in patients undergoing stem cell transplantation which results in cumulative effect causing additive nephrotoxicity due to both nephrotoxic agents^{26,27}.

CONCLUSION

Iatrogenic acute kidney damage is a major cause of morbidity in experimental animals exposed to such nephrotoxic drugs like amphotericin B and cyclosporine, used either alone or in combination. Clinical studies are recommended to assess the extent of iatrogenic renal damage in patients and its economic burden. Efficient and cost effective protective measure may be adopted in clinical setups against such adverse effects⁷.

CONFLICT OF INTEREST

This study has no conflict of interest to declare by any author.

REFERENCES

- 1. Ostermann M, Joannidis M. Acute kidney injury 2016: diagnosis and diagnostic workup. Criti Care 2016; 20(1): 299.
- 2. Choudhury D, Ahmed Z. Drug-induced nephrotoxicity. Med Clin North Am 1997; 81(3): 705-17.
- 3. Iavecchia L, García GC, Gallego MS, Guitart XV, Terrades NR, de la Torre J, et al. Drug-related acute renal failure in hospitalised patients. Nefrologia 2015; 35(6): 523-32.
- 4. Doyle JF, Forni LG. Acute kidney injury: Short-term and longterm effects. Critical Care 2016: 20: 188.
- Wasan KM, Kennedy AL, Cassidy SM, Ramaswamy M, Holtorf L, Chou JWL, et al. Pharmacokinetics, distribution in serum lipoproteins and tissues and renal toxicities of amphotericin B and amphotericin B lipid complex in a hypercholesterolemic rabbit model: single dose studies: Antimicrob Agents Chemother 1998; 42(12): 3146-52.
- 6. Pazhayattil GS, Shirali AC. Drug-induced impairment of renal function 2014; 7: 457-68.
- 7. Khan MWA, Waheed A, Ashraf M, Bakhtiar S, Bashir N, Qazi RA. Role of sodium loading as a remedy for amphotericin B induced nephrotoxicity. Pak Armed Forces Med J 2016; 66(3): 418-22.
- 8. Thanusubramanian H, Bharti, Rahul. Cyclosporine: Sepsis and acute kidney injury. World J Pharm Res 2015; 4 (3): 1479-82.
- 9. Kellum JA, ChawlaLS. Cell-cycle arrest and acute kidney injury: the light and the dark sides. Nephrol Dial Transplant 2016; 31(1): 16-22.
- 10. Ramaswamy M, Peteherych KD, Kennedy AL, Wasan KM. Amphotericin B lipid complex or amphotericin B multiple-dose administration to rabbits with elevated plasma cholesterol levels: Pharmacokinetics in plasma and blood, plasma

lipoprotein levels, distribution in tissues, and renal toxicities. Antimicrob. Agents Chemother 2001; 45 (4): 1184-91.

- 11. Derakhshanfar A, Bidadkosh A, Kazeminia S. Vitamin E protection against gentamicin-induced nephrotoxicity in rats: A biochemical and histopathological study. Iranian J Vet Research 2007; 8(3): 231-8.
- 12. Takacs FJ, Tomkiewicz ZM, Merrill JP. Amphotericin B nephrotoxicity with irreversible renal failure: Ann Intern Med 1963; 59(1): 716-24.
- 13. Tevyashova AN, Olsufyeva EN, Solovieva SE, Printsevskaya SS, Marina I. Reznikova MI, et al. Structure-Antifungal Activity Relationships of Polyene Antibiotics of the Amphotericin B Group. Antimicrob Agents Chemother 2013; 57(8): 3815–22.
- 14. Tang X, Jiao R, Xie C, Xu L, Huo Z, Dai J, et al. Improved antifungal activity of amphotericin B-loaded TPGS-b-(PCLran-PGA) nanoparticles. Int J Clin Exp Med 2015; 8(4): 5150-62.
- 15. El-Azizi M, Farag N, Khardori N. Antifungal activity of amphotericin B and voriconazole against the biofilms and biofilm-dispersed cells of Candida albicans employing a newly developed in vitro pharmacokinetic model. Ann Clin Microbiol Antimicrob 2015; 14(1): 21.
- Laborin RL, Vergas CV Amphotericin B: Side effects and toxicity. Rev Iberoam Micol 2009; 26(4): 223-7.
- Schlottfeldt FS, Fernandes SM, Martins DM, Cordeiro P, Fonseca CD, Watanabe M, et al. Prevention of amphotericin B nephrotoxicity through use of phytotherapeutic medication. Rev Esc Enferm USP 2015; 49(Esp): 73-78.
- Dhodi DK, Bhagat SB, Pathak D, Patel SB. Drug-induced Nephrotoxicity. Int J Basic Clin Pharmacol 2014; 3(4): 591-97.
- 19. Gardier AM, Mathe D, Guedeney X, Barre J, Benvenutti C, Navarro N, et al. Effects of plasma lipid levels on blood

distribution and pharmacokinetics of cyclosporin A. Ther Drug Monit 1993; 15(4): 274-80.

- 20. Bates DW, Su L, Donghui T, Yu DT, Chertow GM, Seger, et al. Correlates of acute renal failure in patients receiving parenteral amphotericin B: Kidney International 2001; 60: 1452-59.
- 21. Bartholomeusz B, Hardy KJ, Nelson AS, Phillips PA. Bosentan Ameliorates cyclosporine A Induced hypertension in rats and primates. Hypertension 1996: 27: 1341-5.
- Guada M, Beloqui A, Kumar MN, Préat V, Dios-Viéitez MC, Blanco-Prieto MJ. Reformulating cyclosporine A (CsA): More than just a life cycle management strategy. J Control Release 2016; 225: 269-82.
- 23. Silva JB, Lima MHM, Secoli SR. Influence of cyclosporine on the occurrence of nephrotoxicity after allogeneic hematopoietic stem cell transplantation: A systematic review Rev Bras. Hematol. Hemoter 2014; 36.
- 24. Higgins R, Ramaiyan K, Dasgupta T, Kanji H, Fletcher S, Lam F, et al. Hyponatraemia and hyperkalaemia are more frequent in renal transplant recipients treated with tacrolimus than with cyclosporin. Further evidence for differences between cyclosporin and tacrolimus nephrotoxicities. Nephrol Dial Transplant 2004; 19(2): 444-50.
- Bennett JE. Antimicrobial Agents Antifungal Agents. Goodman & Gillman's The Pharmacological basis of therapeutics 2006; 11th ed McGrawHill USA 1225-41.
- Furrer K, Schaffner A, Vavricka SR, Halter J, Imhof A, Schanz U. Amphotericin B-deoxycholate as continuous infusion in allogeneic stem cell transplantation. Swiss Med. Wkly 2002; 132: 316-20.
- 27. Trofe-Clark J, Lemonovich TL. Interactions Between Anti-Infective Agents and Immunosuppressants in Solid Organ Transplantation. Am J Transplant 2013; Suppl-4: 318-26.

.....