HRT and Ovariectomized Liver

# EFFECT OF HORMON REPLACEMENT THERAPY ON TOTAL BODY WEIGHT, GROSS APPEARANCE, RELATIVE ORGAN WEIGHT AND VOLUME OF LIVER IN OVARIECTOMIZED RAT MODEL

#### Iram Zakria, Zubia Iftikhar, Humaira Ali, Khadija Qamar, Khadija Mehboob, Bashir Ahmed Janjua\*

Army Medical College/National University of Medical Sciences (NUMS) Rawalpindi Pakistan, \*Quaid-e-Azam Medical College, Bahawalpur Pakistan

#### ABSTRACT

*Objective:* To evaluate the effects of hormone replacement on gross appearance, total body weight and volume of liver in ovariectomized rats.

Study Design: Laboratory-based experimental study.

*Place and Duration of Study:* Department of Anatomy, Army Medical College, Rawalpindi, in collaboration with National Institute of Health, Islamabad, from Mar to Jun 2019.

*Methodology:* Forty, female, healthy, non-pregnant, Sprague dawley rats, 5-6 months of age, weighing  $250 \pm 10g$ , were randomly divided into 4 equal groups (A, B, C and D). Group A served as control and group B was sham operated. Group C i.e. ovariectomized group underwent ovariectomy but was kept untreated. Group D underwent ovariectomy and was treated with injection estradiol (Inj Gravibinan, 2ml, Medipharm. Mfg. Co, Ltd) 2.5 mg/kg via subcutaneous route once weekly for 60 days. All animals were sacrificed after the last injection of estradiol as hormone replacement therapy (HRT) to group D. Gross parameters of liver were observed. Results were analyzed using SPSS version 22. The *p*-value of  $\leq 0.05$  was considered as significant.

*Results:* Ovariectomized (OVX) group showed marked change in colour and consistency of liver, increased total body weight and volume of liver. While these changes started reverting back towards normality in treated group. *Conclusions:* Injection of hormone replacement therapy improved the gross parameters of liver in treated group, 12 weeks after surgery as compared to untreated group.

Keywords: Hormone replacement therapy, Gross appearance, Liver, Ovariectomy, Relative weight, Volume.

This is an Open Access article distributed under the terms of the Creative Commons Attribution License (http://creativecommons.org/licenses/by/4.0), which permits unrestricted use, distribution, and reproduction in any medium, provided the original work is properly cited.

### INTRODUCTION

Benign neoplastic cystic tumors are the most common in young women and have the potential to spread beyond the ovary. A study conducted in 2016 proved statistically significantly increased risk of serous ovarian cancer among women. The mainstay of the management for these tumors remains surgery with removal of affected ovaries<sup>1</sup>. In short, Ovarian cysts, ovarian torsion, tuboovarian abscess, endometriosis and endometrial carcinoma are the causes in which ovariectomy becomes the treatment of choice in young females. Primary ovarian insufficiency (POI) is a rare but important cause of sex steroid deficiency in young females<sup>2</sup>. Such disorders may lead to estrogen depletion<sup>3</sup> which is usually associated with an increase in body weight and body fat accumulation leading to an increased risk of metabolic syndrome, nonalcoholic fatty liver disease (NAFLD), and heart disease<sup>4</sup>. Recent studies have demonstrated that mice with estrogen receptor alpha (ERα) mutations, ovariectomized (ovariectomized) rodents, mice with global ERα knockout, and mice lacking aromatase may undergo loss of estrogen signaling, thereby leading to an increase in liver fat. Estrogen deficiency leads to redistribution of body fat and accumulation of visceral fat, which may cause nonalcoholic fatty liver disease development and progression<sup>5</sup>.

Estrogen prevents liver fat accumulation and stimulates fat oxidation, thereby preventing insulin resistance<sup>6</sup>. It also plays an important role in controlling biological activities. The effects of estrogen are mediated through receptor alpha (a)

Correspondence: Dr Iram Zakria, Anatomy Department, Army Medical College Rawalpindi Pakistan

Email: iramzakria@gmail.com

Received: 24 Oct 2019; revised received: 23 Dec 2019; accepted: 27 Dec 2019

and beta ( $\beta$ ) placed on many extragonadal sites e.g. liver, heart, muscle, bone and brain<sup>7</sup>. Estrogens induce hepatocyte proliferation. These multiple effects are mediated mostly by ER $\alpha$  Moreover, estradiol (E2) signaling in the liver is a genomic reaction which indicates that ER $\alpha$  and/or ER $\beta$  are targets for E2 signaling in the liver<sup>8</sup>. Estradiol shows potent anti-proliferative and anti-inflammatory properties in nonalcoholic fatty liver disease<sup>9</sup>.

The studies have focused the histological effect of ovariectomy on salivary glands. Moreover they have shown that HRT reduces degenerative changes in oral epithelium secondary to ovariectomy<sup>10</sup>. Many studies have been published in the recent years showing role of HRT in ameliorating histological changes in thyroid. Effects of ovariectomy have been studied in liver lipid metabolism and gene expression in rat liver<sup>8-10</sup>. Yet we spotted a scarce literature commenting on gross parameters of marked tissue in the absence of this influential hormone. Speculating this, we planned a study whose purpose was to observe the outcome of hormonal therapy on colour, consistency, volume and weight of liver in ovariectomized rat model however role of extragonadal estrogen would also be accessed in untreated experimental rats. If HRT is found to have ameliorating effect, it may become a useful guide for ovariectomized patients to avoid fatty changes in liver which if left untreated, may progress to Nonalcoholic steatohepatitis (NASH).

# METHODOLOGY

This research was carried out in the department of Anatomy, Army Medical College, Rawalpindi, in collaboration with National Institute of Health (NIH), Islamabad, from March to May, 2019 after approval by Ethical Review Committee of the Army Medical College, Rawalpindi and National University of Medical Sciences, Islamabad.

It was a laboratory based experimental study and non-probability consecutive sampling technique was used. Forty, healthy, female, 5-6 months old, "Sprague Dawley" rats; Weighing  $250 \pm 10$  gm were selected. Animals with any visible pathology in the body were excluded from the study. They were kept in separate cages at controlled room temperature of  $20 \pm 2^{\circ}$ C and 12-hour light and dark cycles were maintained. They were fed on standard laboratory rat chow and water ad libitum.

Rats were randomly divided into four groups A, B, C and D having 10 animals in each group. Rats in group A served as control which only received standard diet and water. While group B, C and D served as experimental groups. Group B was sham operated, while group C and D underwent ovariectomy. To begin with experiment all animals belonging to experimental groups were anesthetized by giving intramuscular injection of a mixture of xylazine-ketamine hydrochloride (xylazine: 5mg/kg and ketamine: 35mg/kg). Anesthetized animal was placed on its dorsal surface. The fur on the rat abdomen was removed with a shaver. The area of surgery was cleaned with ethanol. A small transverse skin incision was made with surgical scalpel blade no. 11 on the middle part of the abdomen slightly towards right, just near to the right nipple of the rat. After accessing peritoneal cavity, the adipose tissue was pulled away until the right uterine tube and the ovary was identified. After identifying the ovary and uterine horn, a braided silk suture (Ethicon mersilk sutures-3/0, Johnson & Johnson Ltd) was applied around the area of the distal uterine horns, that was sectioned thereafter to remove the ovaries. The ovary and associated fat was located and exteriorized by gentle retraction. The procedure was repeated for the left ovary through the same incision slightly extending it to the left. The periovarian fat with the ovary was pulled away from the incision site gently to prevent detachment of a small piece of ovary, which may fall into the abdominal cavity where it may be reimplanted and carry on its normal function. The uterine horn was then returned to the peritoneal cavity after the removal of ovaries. The wound was closed in two layers (muscle and skin) using sterile sutures.

The sham-operated group underwent a similar surgical procedure, exposing the ovaries but placing them again in the same position. Each rat of experimental group received an intramuscular injection of 0.1 ml Penicillin G procaine (300,000 units, Shanxi shuguang Pharmaceutical Co Ltd, China) daily for one week<sup>13</sup>. After one day of last antibiotic injection Group B and C were given subcutaneous injection of sesame oil (0.1 ml/day) once daily, while group D was treated with subcutaneous injection of estradiol 2.5mg/kg/day (inj gravibinan) dissolved in sesame oil (0.1ml/ day) once daily for 60 days.

After 12 week rats were weighed to calculate weight gain. The rats were then sacrificed by

tative parameters e.g body weight gain, volume and relative weight of organ were expressed as mean  $\pm$  SD. Significant difference was determined by using oneway analysis of variance (ANOVA) followed by post Hoc Tukey test. Qualitative variables such as colour and consistency of liver were expressed as frequency and percentages. Chi square test was used for intergroup comparison among these variables. The *p*-value  $\leq 0.05$ was considered significant.

## RESULTS

All the animals stayed alive healthy and active till the end of study. Liver specimens belonging to control group A were reddish brown in colour and soft to firm in consistency

Table-I: Comparison of frequency and percentages of qualitative parameters between control group A and experimental groups C and D.

Parameter	Findings	Groups of animals				<i>p</i> -value		
		Α	В	С	D	A Vs C	A vs D	C Vs D
Colour (appearance)	Reddish brown	10 (100%)	10 (100%)	4 (40%)	7 (70%)	0.011*	0.211	0.239
	Pale brown	-	-	3 (30%)	3 (30%)			
	Dark brown	-	-	3 (30%)	-			
Consistency	Soft to firm	10 (100%)	10 (100%)	4 (40%)	7 (70%)	0.003*	0.211	0.113
	Friable & greasy	-	-	3 (30%)	3 (30%)			
	Nodular	-	-	3 (30%)	-			

Table-II: Comparison of mean values of quantitative parameters between control group A and experimental groups C and D.

Parameters		Mear	<i>p</i> -value				
rarameters	Group A	Group B	Group C	Group D	A vs C	A vs D	C vs D
Weight gain	$2.5 \pm 0.7$	2.5+0.7	$4.1 \pm 0.9$	$3.0 \pm 0.7$	0.001	0.6	0.01
RTBWI	$2.8 \pm 0.2$	$2.8 \pm 0.2$	$3.1 \pm 0.01$	$2.6 \pm 0.2$	0.001	0.02	0.001
Volume of liver	$708.5 \pm 41.9$	$718 \pm 104.3$	$817 \pm 38.9$	$765.5 \pm 102.8$	0.01	0.3	0.03

overdose of anesthetic agent chloroform. The animals were fixed to dissection board and a longitudinal midline incision was made below the ribcage to cut through skin and muscles. Gross analysis of liver based on its colour, consistency and appearance was done. Weight was recorded in gm using digital precision balance and volume was measured in mm3 by formalin displacement method<sup>11-14</sup>. Relative liver weight (RTBWI) was calculated using following formula

$$\text{RTBWI} = \frac{\text{Weight of Organ in gm}}{\text{Weight of body in gm}} \times 100$$

Data was analyzed by using SPSS (Statistical Package for Social Sciences) version 21. Quanti-

which was completely normal. Findings of group B were consistent with those of group A. However, in group C 40% specimen showed normal colour, 30% were pale brown and 30% were dark brown. Moreover, in treated group D, 70% animals showed normal colour while 30% had a mild change in colour. Regarding consistency of liver in group C, 40% were normal, 30% were friable and greasy and rest 30% were nodular. While group D showed normal liver except 30% which were nodular.

On intergroup comparison significant change in colour and consistency were seen in experimental group C when compared with control group A (*p*-value=0.011 & 0.003 respectively). However, in experimental group D these changes were insignificant when compared with control group A and experimental group C (*p*-values

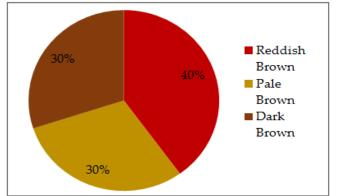

Figure-1: Pie chart showing percentages regarding colour of liver in experimental group C.

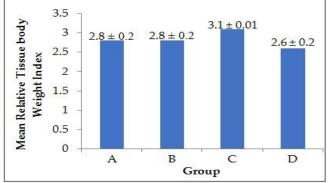

Figure-2: Cluster bar chart showing relative liver weight along with standard deviation among control and experimental groups.

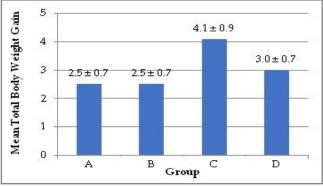

Figure-3: Cluster Bar chart showing total body weight gain along with standard deviation among control and experimental group.

<0.05).

Regarding mean total body weight gain, relative liver weight and volume there was no

difference in findings between control group A and experimental group B. The mean total weight gain in experimental group C was extremely significant when compared with group A (*p*-value 0.001) and group D (*p*-value=0.01). However, this parameter was statistically insignificant in experimental group D when compared with control group A (*p*-value 0.6).

Relative weight of liver increased significantly in intergroup comparison of A and C and D (*p*-value<0.05). Volume of liver showed a significant increase when experimental group C was compared with control group A (*p*-value 0.01) and D (*p*-value 0.03), but the change was insignificant when control group A was compared with treated group D (*p*-value<0.05).

# DISCUSSION

The younger the woman at time of oophorectomy, the greater the risk of deleterious effects. The reason being estrogen deficiency in the body, which causes accelerated aging in many organ system<sup>13-15</sup>. That's why young rats were ovariectomized to observe alteration in gross appearance of liver in the absence of gonadal estrogen, as it is one of the parameters to assess progression towards liver disease. Change in total body weight, relative organ weight and volume of liver were also accessed. Subcutaneous estradiol was given as a treatment to show reversal of these change in experimental group D.

There was significant weight gain when control group A was compared with experimental group C (*p*-value 0.001) which was more remarkable than a study conducted by Neto and his colleagues who demonstrated notable weight gain (*p*-value<0.05) in ovariectomized animals<sup>16</sup>. Interestingly, replacement of estrogen reduced body weight of ovariectomized rats belonging to group D (*p*-value<0.01) when compared with group C. Lower weight gain in treated group D than those untreated rats in group C indicates that low estrogen levels after ovariectomy is responsible for the body weight gain. These results are consistent with a study conducted in 2017 in which ovariectomized receiving estrogen implants in medial amygdala showed significant decrease in body weight (*p*-value<0.05) as compared to control group<sup>17</sup>.

Regarding gross parameters, all the livers of control and sham group were reddish brown in colour and soft to firm in consistency. Contrary to this in experimental group C only 40% livers were normal whilst 30% liver were pale brown (yellow) & friable (greasy) and rest were dark brown and nodular (A vs C, p-value 0.01) This is in accordance with a study according to which steatotic liver has significant chances of having pale-yellow appearance, greasy consistency and multinodular focal spots<sup>18</sup>. The colour is largely caused by retained carotenes and the consistency owing to fat accumulation. However, when estradiol was given to experimental group D the colour and consistency of liver start reverting back towards normal which gives evidence of beneficial role of estrogen on liver architecture.

Only a few studies have demonstrated the effect of hypoestrogenism on relative liver weight. When this parameter was calculated OVX group showed a highly significant increase (pvalue 0.001) in group C. These results are in agreement with two manuscripts. One was conducted by Luo and his colleagues who were in favor of significant increase (p-value<0.05) in relative liver weight in OVX rats<sup>19</sup>, while other study established the same fact with high significance (p-value<0.01)<sup>20</sup>. Administration of estradiol in rats belonging to group D showed a significant decrease in liver weight when compared with group C (*p*-value 0.001) which is in according to a recent study in which OVX rats showed a significant decrease in relative liver weight (pvalue<0.01) after estradiol treatment emphasizing the fact that HRT ameliorates OVX-induced fatty liver9.

This study proved that ovariectomy significantly increased the liver volume in experimental group C when compared with control group A (p-value 0.01) which supports the study conducted by Bian and his colleagues who proved that liver volume is increased in nonalcoholic fatty liver disease (*p*-value<0.001)<sup>21</sup>. Interestingly, when treatment was given, volume significantly reduced in experimental group D (*p*-value 0.03) in comparison with untreated group reinforcing the curative effects of estrogen therapy.

## ACKNOWLEDGEMENT

Authors are thankful to Dr. Hussain Ali, Scientific Officer at Animal House, National Institute of Health, Islamabad for his guidance regarding animal handling. We owe special gratitude to Army Medical College, Rawalpindi, for providing us the opportunity and facilities to do our research.

## Disclosure

We are highly indebted to National University of Medical Sciences, Islamabad for giving us funding for our project.

## CONCLUSION

Hormone replacement therapy has a significant curative effect on altered colour and consistency of liver. It controls total body weight and liver volume. Early treatment may prevent progression to high grades of liver disease which may require interventions that severely effect patient's quality of life.

## **CONFLICT OF INTEREST**

This study has no conflict of interest to be declared by any author.

### REFERENCES

- 1. Karnezis AN, Cho KR, Gilks CB, Pearce CL, Huntsman DG. The disparate origins of ovarian cancers: pathogenesis and prevention strategies. Karnezis, Anthony N 2017; 17(1): 65-70.
- 2. Sullivan SD, Sarrel PM, Nelson LM. Hormone replacement therapy in young women with primary ovarian insufficiency and early menopause. Fertil Steril 2016; 106(7): 1588-99.
- 3. Barakat R, Oakley O, Kim H, Jin J, Ko CJ. Extra-gonadal sites of estrogen biosynthesis and function. Biochemistr Mol Biol Reports 2016; 49(9): 488-90.
- Ryu S, Suh BS, Chang Y, Kwon MJ, Yun KE, Jung HS, et al. Menopausal stages and non-alcoholic fatty liver disease in middleaged women. Eur J Obs Gyne Repro Biol 2015; 190(1): 65-70.
- 5. Warren MP. Visceral fat accumulation: is it caused by estrogen deficiency? Menopause 2015; 22(10): 1030-1.
- 6. Sharma G, Mauvais-Jarvis F, Prossnitz ER. Roles of G proteincoupled estrogen receptor GPER in metabolic regulation. Hodis, Howard N 2018; 176(1): 31-37.
- Vaucher L, Funaro MG, Mehta A, Mielnik A, Bolyakov A, Prossnitz ER, et al. Activation of GPER-1 estradiol receptor downregulates production of testosterone in isolated rat Leydig

cells and adult human testis. Public Lib of Sci One 2014; 9(4): e92425.

- Vacca M, D'Amore S, Graziano G, D'Orazio A, Cariello M, Massafra V, et al. Clustering nuclear receptors in liver regeneration identifies candidate modulators of hepatocyte proliferation and hepatocarcinoma. Public Lib of Sci One 2014; 9(8): e104449.
- Jeong YH, Hur H, Jeon EJ, Park SJ, Hwang J, Lee A, et al. Honokiol improves liver steatosis in ovariectomized mice. Molecules 2018; 23(1): 194-99.
- 10. Liu S, Niu K, Da Y, Liu Y, Zhang J, Wang W, et al. Effects of standardized isopropanolic black cohosh and estrogen on salivary function in ovariectomized rats. Biomed Pharmacother 2018; 97(2): 1438-44.
- 11. Chen H, Zhang X, Jia X, Li Q, Su Q, Wang W, et al. Thyroid disrupting effects of polychlorinated biphenyls in ovariectomized rats: A benchmark dose analysis. Environ Toxicol Pharmacol 2015; 40(3): 733-40.
- Paquette A, Wang D, Jankowski M, Gutkowska J, Lavoie JM. Effects of ovariectomy on PPARa, SREBP-1c, and SCD-1 gene expression in the rat liver. Menopause 2008; 15(6): 1169-75.
- Mohamed DA, Elnegris HM, Wahdan RA. Histological effect of ovariectomy and estrogen replacement on parotid gland of adult albino rat. J Histology Histopathol 2015; 2(1): 23-27.
- 14. Szpinda M, Paruszewska-Achtel M, Woźniak A, Mila-Kierzenkowska C, Elminowska-Wenda G, Dombek M, et al. Volumetric growth of the liver in the human fetus: an anatomical,

hydrostatic, and statistical study. Bio Med Res Int 2015; 4(1): 1-9.

- 15. Rocca WA. Estrogen therapy after bilateral oophorectomy in premenopausal women. Breast Cancer 2015; 50(1): 60-65.
- 16. Neto NIP, Rodrigues MES, Hachul ACL, Moreno MF, Boldarine VT, Ribeiro EB, et al. A hyperlipidic diet combined with short-term ovariectomy increases adiposity and hyperleptinemia and decreases cytokine content in mesenteric adipose tissue. Mediators Inflamm 2015; 15(1): 1-14.
- 17. Estrada CM, Ghisays V, Nguyen ET, Caldwell JL, Streicher J, Solomon MB. Estrogen signaling in the medial amygdala decreases emotional stress responses and obesity in ovariectomized rats. Horm Behav 2018; 98(1): 33-44.
- Berkelhammer C, Cuadros H, Blumstein A, Mesleh G, Patel M. Multifocal nodular nonalcoholic steatohepatitis: resolution with rosiglitazone. Gastroenterol Hepatol 2007; 3(3): 196-99.
- Luo F, Ishigami M, Achiwa K, Ishizu Y, Kuzuya T, Honda T, et al. Raloxifene ameliorates liver fibrosis of nonalcoholic steatohepatitis induced by choline-deficient high-fat diet in ovariectomized mice. Dig Dis Sci 2015; 60(9): 2730-9.
- Quinn MA, Xu X, Ronfani M, Cidlowski JA. Estrogen deficiency promotes hepatic steatosis via a glucocorticoid receptor-dependent mechanism in mice. Cell Reports 2018; 22(10): 2690-701.
- Bian H, Hakkarainen A, Zhou Y, Lundbom N, Olkkonen VM, Yki-Järvinen H. Impact of nonalcoholic fatty liver disease on liver volume in humans. Hepatol Res 2015; 45(2): 210-19.

.....